

## Healing Group

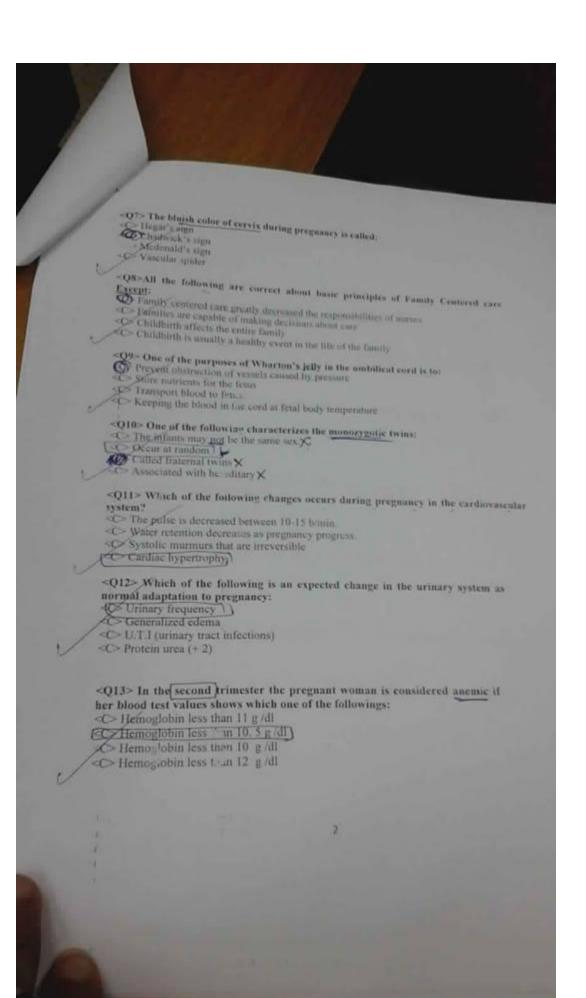

nr. Reem

	<q145 are<="" th="" white=""></q145>
	Gastrointesting of the following of
	Gastrointestinal system during pregnancy:  (C) Pyrosas  (E) Hyperensesis gravid as
	Hyperconesis gravid arun)
	Toperconesis gravid arous
	Constitution gravid arun)
	Poslism
	COIS» Formation of sperm begins during fetal life. PSP
	I The mation of sperm begins during
	Constant term the ASD
2	
	CO16> The endometrium is reaching its maximum thickness during the Proliferative
	Phase.
	Co True
	(Claim)
	(4.14.5)
	<015 w.
	<q1> When assessing a pregnant woman, you noticed brown spots on her face. You Collegence</q1>
	should document: You sourced brown spots on her face. You
-	
	C Linea nigra
	*C* Keratosis
	C Stria gravidarum
	Q15 Which of the following positions is the most appropriate for the
	pregnant women during pregnancy;
	C-High fewler position.
	Elucral position
	C Supme position.
	-C- Subme producit.
2	Which of the foll-wing is a presumptive sign of pregnancy?
	(Amenorrhex)
	Abdominal enlargement
	C> Uterine souffle
	≪ Rallottement
	- Danish Color
	Q20> Dania is experiencing " morning sickness" the nurse counsels her to do all of the **
	following except:
	C A void an empty stomach
	A void an empty stomach
	Eat small frequent meals
	Orink fluid early before getting out of bed in the morning
	AC Avoid cocking odors -
	· ·

O21 Fetal period extends from Same with the correct answer (s):
-Q21> Fetal period extends 6
-Q21> Fetal period extends from Salve to Salve answer (s): -Q22> Endometrium after implantation is called decide.
<q23> Removal of each implantation is called a located</q23>
head) refer to
head) refer to Copen Ci bo 100  Copen Ci
THE PARTY OF THE P
TENTAL CHOV
TO DESIGNATION
MOUNT Occurs in the
Q26> Deficiency of
Mega bh stic courses can lead
Pregnancy: (please mention one)
pregnancy (please mention one)
Gluco uvin / uvin stenosis
VIVI SPENOSIS
<q28> Before twentieth century this return</q28>
(please mention one) Post Portum Steeding
<029> What is the rationale behind the
Pregnancy? The Inches Place Place Place Programme Pregnancy?
increase in RBC And lead to diluted blad
Q30> When assessing a pregnant woman, you noticed pink stretching lines over
her abdomin. You should document this
as Styla gravm